

Laparoscopic Total Omentectomy in Early Stage Ovarian Cancer

Eren KAYA, MD

Obstetrics & Gynecology

Acibadem University



CASE

- 33 year old female patient
- Incidental ovarian mass
- Diagnostic laparoscopy
 - Peritoneal-omental-subdiaphragmatic tumor implants
- Pathology
 - Serous ovarian tumor with microinvasion
- Laparoscopic Omentectomy



1.2





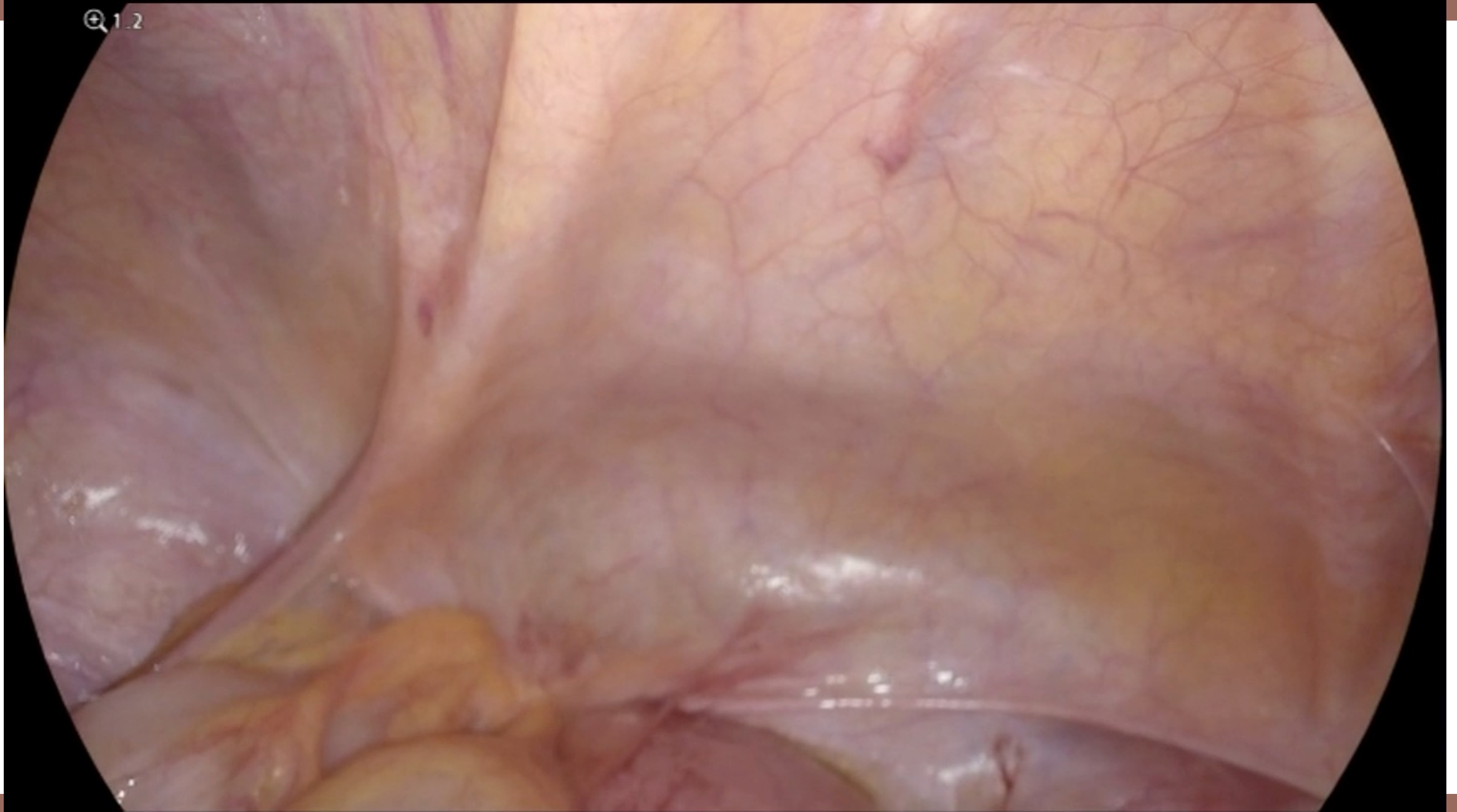

Thank you for your attention

